Orthopedic Foundation for Animals

Preliminary Elbow Dysplasia Evaluation Report

CREEKSIDE'S LUCKY LANEY registered name

LABRADOR RETRIEVER

film/test/lab

900079000922566 tattoo/microchip/DNA profile

2422089 application number

01/10/2023 date of report

Owner

HEIDI BOGUE 3394 COOK RD MEDINA OH 44256

SS27855405 registration no.

F sex 05/31/2021 date of birth 19 age at evaluation in months

Veterinarian

ANIMAL CLINIC NORTHVIEW (REPRO) 36400 CENTER RIDGE RD - SIDE DOOR NORTH RIDGEVILLE OH 44039

Preliminary Elbow Dysplasia Evaluation Report

ELBOW JOINTS -- FLEXED LATERAL VIEW

 $\underline{\mathcal{N}}$ negative for elbow dysplasia

L__√__ R__√___

ELBOW DYSPLASIA GRADE I

GRADE II GRADE III

L	R
L	R
L	R

RADIOGRAPHIC FINDINGS

degenerative joint disease (DJD) ununited anconeal process (UAP) fragmented coronoid process (FCP) osteochondrosis

L	R
L	R
L	R
L	R

Kellersin

G.G. KELLER, DVM, MS, DACVR CHIEF OF VETERINARY SERVICES

2300 E Nifong Blvd | Columbia MO 65201 | Phone (573) 442-0418 | Fax (573) 875-5073 | ofa@offa.org | www.ofa.org



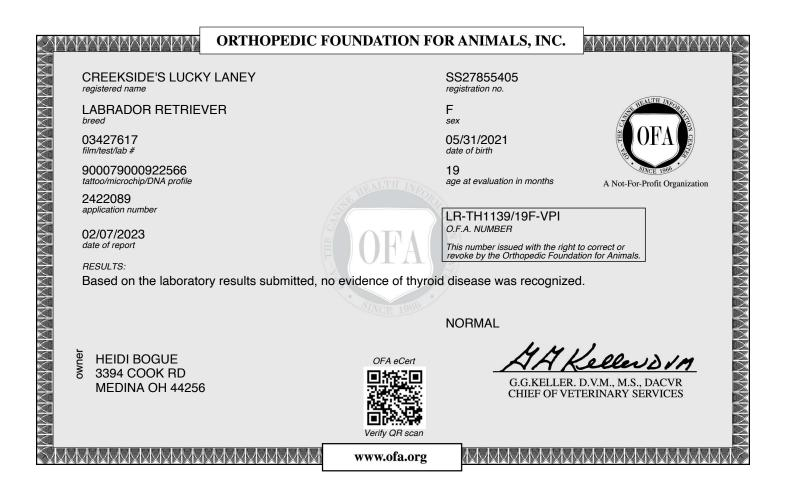

This electronic OFA certificate was generated on: 02/07/2023

This certification can be verified on the OFA website by entering the dog's registration number into the orange search box located at the top of the page or by scanning the QR code above.

If there are any errors on this certificate, please email CORRECTIONS@OFFA.ORG to request a correction.

Orthopedic Foundation for Animals, Inc. 2300 E. Nifong Blvd. Columbia, MO 65201-3806

OFA website: www.ofa.org E-mail address: ofa@offa.org Phone number: 573-442-0418 Fax number: 573-875-5073

ORTHOPEDIC FOUNDATION	N FOR ANIMALS, INC.	
CREEKSIDE'S LUCKY LANEY	SS27855405 registration no.	
LABRADOR RETRIEVER	F sex	
film/test/lab #	05/31/2021 date of birth	
900079000922566 tattoo/microchip/DNA profile	19 age at evaluation in months A Not-For-Profit Organization	
2422089 application number	LR-BCA1939/19F-VPI	
01/06/2023 date of report	O.F.A. NUMBER This number issued with the right to correct or revoke by the Orthopedic Foundation for Animals.	
RESULTS: Normal cardiovascular examination via auscultation - No evidence of congenital or acquired heart disease was noted. Since acquired heart disease may develop later, these evaluation results remain valid for one year, and annual examinations are recommended to continue to monitor cardiac health. NORMAL/CLEAR		
HEIDI BOGUE OFA eCer 3394 COOK RD MEDINA OH 44256	G.G.KELLER. D.V.M., M.S., DACVR CHIEF OF VETERINARY SERVICES	
www.ofa.o		

This electronic OFA certificate was generated on: 01/06/2023

This certification can be verified on the OFA website by entering the dog's registration number into the orange search box located at the top of the page or by scanning the QR code above.

If there are any errors on this certificate, please email CORRECTIONS@OFFA.ORG to request a correction.

Orthopedic Foundation for Animals, Inc. 2300 E. Nifong Blvd. Columbia, MO 65201-3806

OFA website: www.ofa.org E-mail address: ofa@offa.org Phone number: 573-442-0418 Fax number: 573-875-5073

Orthopedic Foundation for Animals

Preliminary Hip Dysplasia Evaluation Report

CREEKSIDE'S LUCKY LANEY registered name

LABRADOR RETRIEVER breed

film/test/lab #

900079000922566 tattoo/microchip/DNA profile

2422089 application number

01/10/2023 date of report

Owner

HEIDI BOGUE 3394 COOK RD MEDINA OH 44256

Veterinarian ANIMAL CLINIC NORTHVIEW (REPRO) 36400 CENTER RIDGE RD - SIDE DOOR NORTH RIDGEVILLE OH 44039

Preliminary Hip Dysplasia Evaluation Report

EXCELLENT HIP JOINT CONFORMATION superior hip joint conformation as compared with other individuals of the same breed and age

GOOD HIP JOINT CONFORMATION well formed hip joint conformation as compared with other individuals of the same breed and age

FAIR HIP JOINT CONFORMATION

minor irregularities of the hip joint conformation as compared with other individuals of the same breed and age

BORDERLINE HIP JOINT CONFORMATION marginal hip joint conformation of indeterminate status with respect to hip dysplasia at this time --Repeat study in six months

MILD HIP DYSPLASIA radiographic evidence of minor dysplastic changes of the hip joints

MODERATE HIP DYSPLASIA well defined radiographic evidence of dysplastic changes of the hip joints

SEVERE HIP DYSPLASIA radiographic evidence of marked dysplastic changes of the hip joints

__left ____

____ right

RADIOGRAPHIC FINDINGS

subluxation

remodeling of femoral head/neck

osteoarthritis/degenerative joint disease

shallow acetabula

acetabular rim/edge change

ellersim

G.G. KELLER, DVM, MS, DACVR CHIEF OF VETERINARY SERVICES

2300 E Nifong Blvd | Columbia MO 65201 | Phone (573) 442-0418 | Fax (573) 875-5073 | ofa@offa.org | www.ofa.org

unilateral

_ spondylosis

panosteitis

transitional vertebra



SS27855405 registration no. F sex 05/31/2021 date of birth 19 age at evaluation in months